

ANATOMY OF THE FOOT

<http://dratef.net/>

<http://dratefahmed.blogspot.com/>

<http://tv.dratef.net/>

<http://books.dratef.net/>

<http://feeds.feedburner.com/Dratefnet>

<https://www.facebook.com/onlinemedicalbook/>

<https://www.facebook.com/onlineSurgicalbook/>

<https://twitter.com/DrATEFAHMED>

<https://twitter.com/medicalbook1>

<https://www.instagram.com/dr.atefahmed/>

<https://www.linkedin.com/in/dratef/>

<https://www.pinterest.com/shoppingdealer2/>

<http://feeds.feedburner.com/semnatv/wxHK>

<http://shoppingdealer.com/>

<http://ymarryme.com/>

<http://semnatv.com/>

Anatomy of the Foot

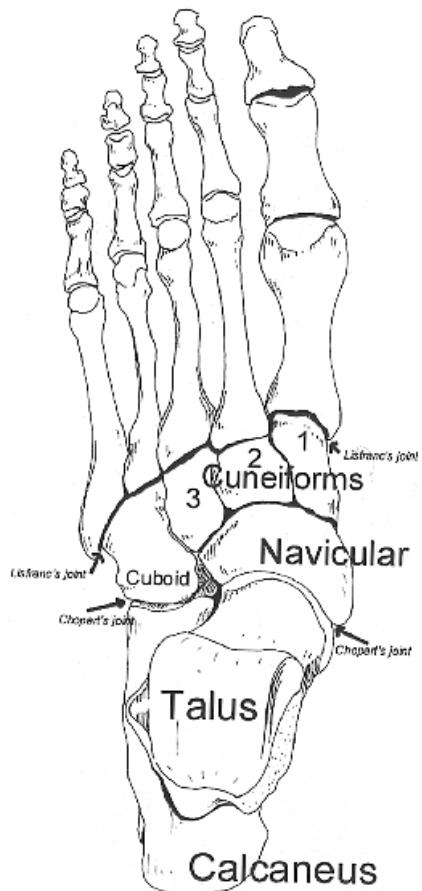

Figure A1 Dorsal aspect of the bones in the foot

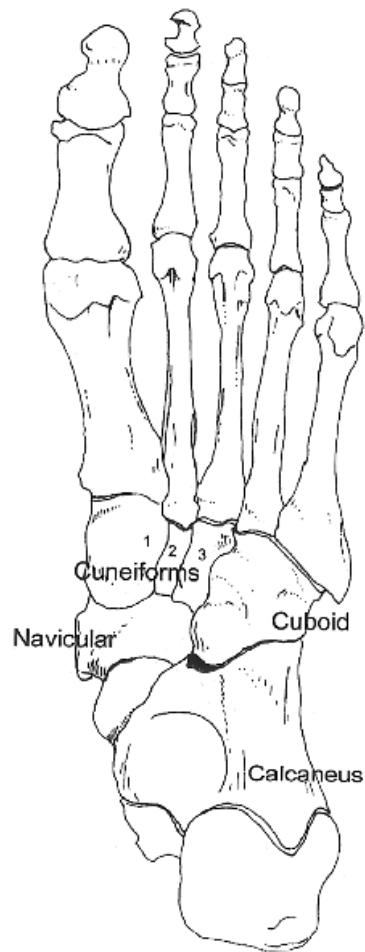

Figure A2 Plantar aspects of the bones in the foot

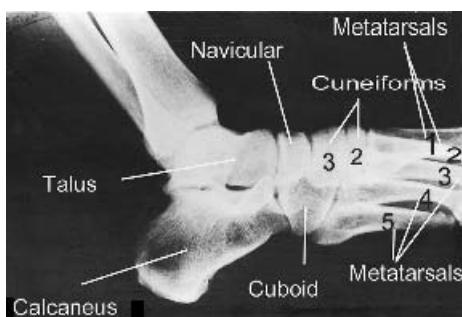

Figure A3 Plain radiograph of the foot shown in lateral view

Best and top Medical products at medical categoery at

<http://shoppingdealer.com/>